NORMAL RESPIRATORY MUCOSA, PRECURSOR LESIONS AND LUNG CARCINOMAS: DIFFERENTIAL EXPRESSION OF HUMAN MUCIN GENES

Marie-Christine Copin¹, Marie-Pierre Buisine, Louise Devisme¹, Xavier Leroy¹, Fabienne Escande, Bernard Gosselin¹, Jean-Pierre Aubert and Nicole Porchet

Unité INSERM U377, Laboratoire de Recherche Gérard Biserte. Service d'Anatomie et Cytologie Pathologiques¹ Laboratoire de Biochimie et Biologie Moléculaire, Hôpital C. Huriez. CHRU Lille, France. Faculté de Médecine, Université de Lille II, Lille, France

TABLE OF CONTENTS

1. Abstract

2. Introduction

2.1. Secretory cells in Normal Airways and the Repair Process

2.2. Lung Non-Neuroendocrine Carcinomas : Pathology and Histogenesis

2.3. Mucin Genes

3. Mucin gene expression in normal respiratory tissues

3.1. Fætal Tissues

3.2. Adult Tissues

4. Mucin gene expression in lung carcinomas and precancerous lesions

- 4.1. Precursor Lesions of Squamous Cell Carcinoma, Invasive Squamous Cell Carcinoma
- 4.2. Adenocarcinoma

5. Perspective

6. Acknowledgments

1. 7. References

1. ABSTRACT

Mucins are glycoproteins synthesized by epithelial cells and thought to promote tumor-cell invasion. Eight human mucin genes have been well characterized: MUC2, MUC5AC, MUC5B, MUC6 map to 11p15.5 and encode secretory gel forming mucins while MUC1, MUC3, MUC4, MUC7 are scattered on different chromosomes and encode membrane-bound or secreted mucins. The expression pattern of the mucin genes is complex in normal airways involving six genes, mainly MUC5AC and MUC5B in mucus-producing cells and MUC4 in a wide array of epithelial cells. MUC5AC overexpression in metaplasia, dysplasia and normal epithelium adjacent to squamous cell carcinoma provides additional arguments for a mucous cell origin of preneoplastic squamous lesions. MUC5AC and MUC5B expression is related to mucus formation in adenocarcinomas. Mucinous bronchioloalveolar carcinoma (BAC) has a particular pattern of mucin gene expression indicating that it has sustained a well-differentiated phenotype similar to the goblet cell, correlated with distinctive features i.e. a noninvasive pattern and a better prognosis than nonBACs. MUC4 is the earlier mucin gene expressed in the foregut, before epithelial differentiation and is expressed independently of mucus secretion both in normal adult airways and carcinomas. These findings are in

favor the histogenetic theory of non-small-cell carcinoma originating from a pluripotent mucous cell.

2. INTRODUCTION

2.1. Secretory Cells in Normal Airways and the Repair Process

The major cell types constituting the pseudostratified, ciliated and columnar surface epithelium which line trachea and bronchi are basal cells, secretory cells, and ciliated cells (Figure 1). The surface epithelium becomes simple cuboidal in bronchioles. Ciliated cells predominate, interspersed by goblet cells which are more numerous in trachea than bronchi and are rarely found in bronchioles less than 1 mm diameter (1). Two cell types secrete mucus in the surface epithelium: the goblet cell and the mucus-small-granule cell which is less differentiated (2). This latter type might correspond to the serous cell described in animals and foetal humans and infrequently found in adult human small bronchi and bronchioli (1). Transitional cells, serous-mucous cells, have already been described, in rats made bronchitic by inhalation of cigarette smoke or in areas of human normal epithelium in lungs resected for carcinoma (3). Ultrastructural examination has

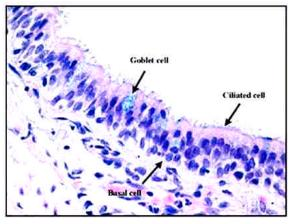

Figure 1. Normal respiratory mucosa. HES (Hematoxylin Eosin Saffron). Magnification, x400.

shown that these cells contain secretory granules of the mucous type and electron-dense cores ressembling serous granules. Mucous cells have various functions: they produce mucus to protect the lining mucosa from dehydration and damage from inhaled particles, pathogens and chemical irritants (4) and they act as progenitors of ciliated and other epithelial cell types in lung development and repair process (5.6.7). Studying the histogenesis of metaplastic change in human and hamster respiratory epithelium in vitro, Trump et al. (2) showed that mucous cell hyperplasia bears close relationship to squamous metaplasia, which is a frequent change following injury, arising subsequently by division of mucous cells called small-mucous-granules cells. These results were conflicting in regard to previous hypothesis applied to tracheobronchial epithelium and uterine cervix where basal cells were thought to be the stem cells. Moreover, during lung development, ciliated cells and secretory cells differentiate prior to basal cells (8).

The submucosal glands form a major source of tracheobronchial mucus. They are numerous in cartilaginous bronchi. The gland unit is of tubuloalveolar-type composed of a narrow ciliated duct, a collecting duct of intermediate morphology, mucous tubules and mucous and serous acini.

The Clara cells are located in terminal bronchioles acting as the stem cell of small airways where basal cells and mucous cells are normally sparse. Ciliated cells, mucous cells and also type II pneumocytes may develop from the Clara cell subsequent to its division and differentiation (9,10).

The mature alveolar epithelium is simple, composed of two cell types, type I and type II pneumocytes. Type I cells cover the surface of alveoli by very thin cytoplasmic sheets whereas type II cells are sparse and located in the corners of alveoli. Autoradiographic studies have demonstrated that during repair of lung injury, alveolar type II cells proliferate and differentiate into alveolar type I cells (11,12,13).

2.2. Lung Non-Neuroendocrine Carcinomas: Pathology and Histogenesis

Lung cancer is one of the most commonly diagnosed malignancies in Europe and United States and the first cause of cancer death in the developing world. Despite more accurate tumour staging and treatment planning, the prognosis of non-small-cell carcinomas (NSCLC) is poor (5-year survival rates less than 20%) (14,15). Small-cell carcinoma accounts for 25 percent of cases of lung cancer. The remaining 75 percent of lung cancer fall into NSCLC that include several histologic subtypes such as squamous cell carcinoma. adenocarcinoma and large-cell undifferentiated carcinoma (16). In Europe, squamous cell carcinoma is the most frequent NSCLC subtype accounting for about 40 percent of all lung cancers while adenocarcinoma represents 15 to 25 percent of these malignancies. Several large studies have demonstrated a change in the incidence of the different histologic subtypes of lung cancer with adenocarcinoma dramatically increasing particularly in the United States where it is now the most common subtype (15.17.18). The reasons for this increase are unclear but may be related to changes in types of cigarette smoked. Smoker of filter cigarettes tends to inhale the smoke more deeply than the smoker of plain cigarettes. Thus, the peripheral lung is exposed to higher amounts of nitrogen oxides, nitrosated compounds and lung-specific smoke carcinogens (19). A higher smoke delivery of the organspecific lung carcinogen NNK to the peripheral lung is a major contributor to the increased risk of cigarette smokers for lung adenocarcinoma (20). The increase in bronchioloalveolar carcinoma's (BAC) incidence contributes also to the higher incidence of adenocarcinoma (21,22).

Lung adenocarcinomas are known to be very heterogeneous clinically and histologically both within the different subtypes (acinar, papillary, bronchioloalveolar, solid with mucin formation and mixed) according to the World Health Organization (WHO) classification (16) and within a same tumour. BAC is a particular subset of adenocarcinoma associated with different histological subtypes (mucinous, nonmucinous and mixed) and a better prognosis. The definition of bronchioloalveolar carcinoma is now restricted to only noninvasive tumours without stromal, vascular, or pleural invasion. Moreover, adenocarcinomas with an invasive acinar, solid or papillary component are classified as nonBACs (mixed subtype) even in case of predominant bronchioloalveolar pattern (16). Therefore, classification of lung carcinomas is of great importance and the most meaningful classification will likely to have both biological basis and prognostic Histologically. adenocarcinoma implications. is characterized by glandular formation with mucin secretion while squamous cell carcinoma is characterized by keratinization and desmosomes (16).

Multiple sequential morphologic changes are described in the development of squamous carcinoma in the large airways, particularly in smokers and reflect sequential steps in carcinogenesis. It is now commonly accepted that squamous cell carcinoma arises from squamous metaplastic epithelium with progressive dysplasia (23). The WHO uses the term "preinvasive" for these "epithelial abnormalities that are cytologically neoplastic but do not penetrate the basement membrane" (16). Mucosal changes in the large airways that may precede or accompany invasive squamous carcinoma include hyperplasia (goblet cell or basal/reserve cell hyperplasia), metaplasia, which are generally thought to be reversible. These changes are followed by varying degrees of squamous dysplasia and squamous carcinoma in situ, from which an invasive carcinoma may develop (24.25).Molecular abnormalities correlate with morphologic changes in keeping with a multistage model of carcinogenesis. For instance, several studies have demonstrate increasing p53 immunoreactivity in increasing grades of dysplasia (26,27,28) or increasing frequency of p16 methylation during disease progression from basal cell hyperplasia (17%) to squamous metaplasia (24%) to carcinoma in situ (50%) lesions (29). According to the "field-cancerization theory", the chronic exposure of the entire bronchial epithelium to carcinogens (i.e. cigarette smoke) leads to an increased risk for multistep cancer development.

2.3. Mucin Genes

Mucins constitute a heterogeneous group of highly O-glycosylated macromolecules synthesized by a wide variety of epithelial tissues and thought to promote tumor-cell invasion and metastasis. They have a characteristic aminoacid composition, with a high content of threonine and serine carrying O-linked glycan chains and distributed in tandemly repeated motifs in the central part of the protein backbone. There are secretory or membraneassociated forms of mucins. Secretory mucins form the mucus gel and contain almost 80% carbohydrates by weight. To date, 8 human mucin genes (which encode the apomucin backbone): MUC1 to MUC4, MUC5AC, MUC5B, MUC6 and MUC7 have been well characterized from various epithelial tissues or mucosae including airways though not all have been completely sequenced (30,31,32). More recently, additionnal cDNA clones have been proposed as MUC8 (33), MUC9 (34), MUC11 and MUC12 (35) but their expression are not so well defined. The family of four genes MUC2, MUC5AC, MUC5B, MUC6 maps to 11p15.5 (36) and encodes large secretory gel forming mucins containing cystein-rich subdomains. The other genes MUC1, MUC3, MUC4, MUC7, MUC8 are scattered on different chromosomes (37) and encode membrane-bound or secreted mucins having other peptide organizations, the first and the best known of them being MUC1.

Several arguments suggest that mucins play a role in tumour-cell invasion and metastasis, resulting in prognostic implications. MUC1 is a transmembrane molecule with a large extracellular domain protruding high above the cell surface thought to reduce cell-cell and extracellular matrix (ECM)-cell adhesion in cancer cells (38,39) but direct evidence for a role of specific mucin genes in tumor progression is lacking. One study shows that splenic-portal inoculation in athymic mice of MUC2 antisense construct in highly metastatic human colon

cancer cells resulted in a reduction in MUC2 levels and a marked decrease in liver colonization (40). Sialomucin complex (SMC), a rat homologue of the human mucin MUC4 isolated from highly metastatic ascites 13762 mammary adenocarcinoma cells is thought to potentiate metastasis by sterically disruption of molecular interactions for cell-cell and cell-ECM adhesions and by suppression of anti-tumor immunity by inhibition of interactions between cytotoxic lymphocytes and target tumor cells (41). One recent study shows that in vivo, subcutaneous injection of SMC-overexpressing cells results in substantially greater lung metastasis than injection of SMC-repressed cells. Moreover, injection of A375 human melanoma cells followed by in vivo induction of SMC overexpression within the solid tumor resulted in spontaneous distant metastasis (42).

Physiological expression patterns of most of these genes have been studied in different laboratories using various techniques including northern blot, dot blot, reverse dot blot, RT-PCR or *in situ* hybridization. With the differentiation state of epithelial cells and with malignant transformation, the tissue and cell-specific expression of mucin genes becomes dysregulated (43,44). The pattern of mucin mRNA and glycoproteins are frequently altered in adenocarcinomas compared to normal tissues. Alterations include increased, decreased, lost or aberrant expression of mucin mRNA. Immunohistochemical studies using antibodies that recognize the tandem repeat sequences of apomucin have shown an increased immunoreactivity in carcinomas compared with normal tissues, most likely due to incomplete glycosylation and exposure of peptide epitopes (45). So, studies of apomucin expression necessitate antibodies whose epitopes are not obscured by glycosylation. There is now a great interest in mucins as markers of differentiation and tumor progression.

3. MUCIN GENE EXPRESSION IN NORMAL RESPIRATORY TISSUES

Four of the mucin genes (MUC4, MUC5AC, MUC5B and MUC 8) were isolated by screening a human tracheobronchial cDNA library, MUC4, MUC5AC and MUC5B in our laboratory with a polyclonal antiserum raised against deglycosylated glycopeptides purified from human sputum (46,47). MUC4, MUC5AC and MUC5B demonstrate to encode major airway mucins by northern blot analysis and *in situ* hybridization performed using normal specimens. The expression of seven mucin genes (MUC1, MUC2, MUC4, MUC5AC, MUC5B, MUC7 and *MUC8*) has been demonstrated in normal tracheobronchial mucosa by northern blot (32,33,46,47,48,49). In contrast to northern or slot blot analysis, in situ hybridization which is a sensitive technique allows the cellular localization of the signal and the determination of the expression pattern of mucin genes in human adult mucosae. The tandem repeat organization and the choice of 'consensus' oligonucleotide probes specific for the tandem repeat of each gene is a convenient way of obtaining the amplification of the signal by hybridizing a maximum number of small probes all along the same mRNA molecule (50) (Table 1). Recent studies have characterized the pattern of mucin gene

Gene	Oli	gonuc	leotid	le sequ	ience													
MUC1	5′	GTC	CGG	GGC	CGA	GGT	GAC	ACC	GTG	GGC	TGG	GGG	GGC	GGT	GGA	GCC	CGG	3′
MUC2	5′	GGT	CTG	TGT	GCC	GGT	GGG	TGT	TGG	GGT	TGG	GGT	CAC	CGT	GGT	GGT	GGT	3′
									Т									
MUC3	5′	GGT	GGT	CTC	GGT	GGT	GGT	GAT	<ga< td=""><td>AGA</td><td>AGT</td><td>GAA</td><td>GCT</td><td>GGG</td><td>AGT</td><td>ACT</td><td>GTG</td><td>3′</td></ga<>	AGA	AGT	GAA	GCT	GGG	AGT	ACT	GTG	3′
									G									
MUC4	5′	GTC	GGT	GAC	AGG	AAG	AGG	GGT	GGC	GTG	ACC	$\mathrm{T}\mathrm{G}\mathrm{T}$	GGA	TGC	TGA	GGA	AGT	3′
MUC5AC	5′	AGG	GGC	AGA	AGT	TGT	GCT	CGT	TGT	GGG	AGC	AGA	GGT	TGT	GCT	GGT	TGT	3′
MUC5B	5′	TGT	GGT	CAG	CTC	TGT	GAG	GAT	CCA	GGT	CGT	CCC	CGG	AGT	GGA	GGA	GGG	3′
MUC6	5′	TTC	AGG	ATG	GTG	TGT	GGA	GGA	AGC	ATG	TGA	GTG	GAG	AGA	TGT	AGA	AGT	3′
MUC7	5′	CGG	TGG	AGC	TGG	TGT	AGT	TGC	AGA	AGG	TGT	GGG	TGG	GGC	AGC	TGT	GGT	3′

Table 1. Oligonucleotide probe sequences for in situ hybridization

Table 2. Cytodifferentiation during lung development.Major events

Gestation	Major events			
To 6 weeks	Lung buds form	J22-J26		
	Lung primordia	J28		
6-16 weeks	Neuroendocrine cells	8 wk		
	Ciliated cells	10-13 wk		
	Mucous cells	13-14 wk		
	Submucosal glands	15-16 wk		
17-24 weeks	Basal cells	17 wk		
	Clara cells	19 wk		
	Alveolar cells	22 wk		
25 weeks	Complete division of conducting	28 wk		
to term	airways			
	Acini formation			
	Surfactant maturation			

expression in normal adult and fetal lung with regard of their cellular localization and variations along the respiratory tract (51-54).

3.1. Fœtal tissues

The primitive lung is a small epithelial tubule originating as a diverticulum from the foregut 22-26 days after fertilization. This bud then grows on either side of the foregut as the embryonic lungs, with a striking multiplication of branches by sequential budding and segmentation and progressive elongation giving rise to airways and distal alveoli. As branching proceeds, the lung epithelium undergoes cytodifferentiation (Table 2). In fetal respiratory epithelium, secretion of mucus begins by 13 wk of gestation, although the biologic role of fetal derived mucus *in utero* remains largely unknown (1).

Mucin gene expression is subjected to profound differential regulation during human fetal development from 6.5 to 27 wk of gestation (53). MUC4 is the first mucin gene to be expressed, as early as 6.5 wk after gestation, initially occurring in the embryonic foregut before organogenesis. MUC1 and MUC2 are expressed from 9.5 wk of gestation in trachea, bronchi, epithelial tubules and terminal sacs. At this stage of gestation, the tracheal epithelium is poorly differentiated, with ciliated cells only appearing between 11 and 12 wk and secretory cells appearing by 13 wk. These cells develop at later stages of gestation in bronchi as differentiation proceeds peripherally through the tissue. For MUC2, the labeling was located in all surface epithelial cells and was distributed throughout the cytoplasm up to 13 wk of gestation. After this time, the labeling was confined to

basal cells of the pseudostratified epithelium, up to 23wk. Thus *MUC1*, *MUC2*, and *MUC4* are expressed in fetal lung before epithelial cytodifferentiation into ciliated or secretory cells (53). In contrast, *MUC5AC* and *MUC5B* expression is initiated concomitantly with epithelial cell differentiation around 13 wk of gestation in epithelial folds and gland ducts (53). In addition, *MUC5B* is detected in mucous acini as soon as they form, from the 18th week (53). Finally, the late onset of *MUC7* expression is confined to serous cells at 23 wk of gestation and appears to be associated with the cytodifferentiation of this cell type (51, 53). MUC3 and MUC6 mRNA are not detected in trachea, bronchi, bronchioles, terminal sacs or alveoli (51,53).

3.2. Adult tissues

We have analyzed by in situ hybridization the expression patterns of MUC1-MUC4, MUC5AC, MUC5B, *MUC6*, *MUC7* in normal airways (50,53,54), completed by immunohistochemistry for the secreted mucins (MUC2, MUC5AC, MUC5B and MUC6) with specific antibodies for MUC2, MUC5AC, MUC5B and MUC6 apomucins (antibodies features are listed in Table 3). We showed that the mucin gene expression pattern is complex in normal airways and lung involving six genes MUC1, MUC2, MUC4, MUC5AC, MUC5B and MUC7 expressed in an array of epithelial cells exhibiting various phenotypes: MUC1, MUC2, MUC5B and MUC7 in the submucosal glands and MUC1, MUC2, MUC4 (Figure 2), MUC5AC and MUC5B in the surface epithelium. In distal bronchioles, Clara cells express MUC1 and MUC4 (data unpublished). The alveolar type II epithelial cells express the MUC1 glycoprotein detected by immunohistochemistry (59) but any other mucin genes are detectable (53,54). In our experience, the two types of alveolar cells express MUC1 by immunohistochemistry (data unpublished) using M8 antibody which recognizes the tandem repeat sequences (60.61).

The two major sites of mucus production in airways are goblet cells in surface epithelium and mucous cells in submucosal glands. MUC5AC and MUC5B are two secreted mucins, encoded by the 11p15.5 mucin gene cluster, which are associated with mucus secretion in airways, MUC5AC in surface epithelium and MUC5B in submucosal glands (52-54). MUC5AC mRNA and protein are located in the more specialized cells for mucus secretion, i.e., the goblet cells. *MUC5B* mRNA and protein

Antibody	Specificity	Туре	Peptide Amino Acid Sequence	Ref
LUM2-3	MUC2 N-terminal	Rabbit polyclonal	NGLQPVRVEDPDGC	55
	to the D4 domain			
CLH2	MUC5ACTR	IgG1-MoAb	TTSTTSAP	56
			SAPTTSTTSAPT	
			CTTSTTSAPTTSTTSAPTTS	
LUM5B-2	MUC5B TR	Rabbit polyclonal	RNREQVGKFKMC	57
CLH5	MUC6 TR	IgG1-MoAb	SFQTTTTYPTPSHPQTTLPC	58

Table 3. Characteristics of the antibodies used

TR : Tandem Repeat

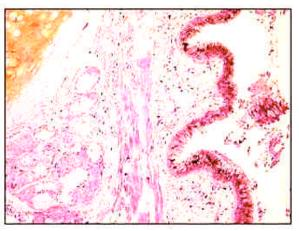

Figure 2. Normal intrapulmonary bronchus. Expression of *MUC4* gene mRNAs by *in situ* hybridization. The signal is intense in the surface epithelium and undetectable in submucosal glands. Magnification, x100.

are essentially detected in the mucous cells of submucosal glands and in gland ducts, serous cells being negative. Therefore, MUC5AC expression is stronger in trachea and main bronchi where goblet cells are numerous, compared with intrapulmonary bronchi. The intensity of the expression decreases in the epithelium of segmental bronchi but remains strong at the joining up of the proximal ciliated duct and the surface epithelium. MUC5AC is undetectable in bronchioles of less than 1 mm diameter and alveolar epithelial cells. For the same area of normal bronchial mucosa, the intensity of MUC5AC expression decreases from the surface epithelium to the submucosal glands where it is absent (54). MUC5B is expressed in some of the goblet cells of the surface epithelium while each goblet cell express MUC5AC. These two subtypes of goblet cells respectively MUC5AC+, MUC5B+ and MUC5AC+, MUC5B- could reflect cells at varying stages of mucin synthesis (54). Both biochemical studies and MUC gene expression by in situ hybridization show that MUC5AC is the major component of mucus in normal airways and is produced mainly by goblet cells (50, 53, 54, 62, 63). MUC2 mRNA and protein are weakly expressed in the surface epithelium, in some of the goblets cells and within submucosal glands, in mucous cells and in some of

the serous cells. So, MUC2 is not a prominent mucin in respiratory secretions as already suggested by biochemical analysis of respiratory tract secretions (62). Consequently, several studies have suggested a role for MUC2 in the pathogenesis of inflammatory airway disorders (63,64). Moreover, transcriptional activation of MUC2 by Pseudomonas aeruginosa lipopolysaccharide may play a role in the pathogenesis of cystic fibrosis (65). We have observed (unpublished data) in one case of cystic fibrosis an intense expression of MUC2 in basal cells by in situ hybridization, similar to MUC2 expression in fetuses up to 23wk, in contrast to the weak and diffuse expression in normal adult mucosa. Transcriptional activation of MUC2 and its location in pluripotential stem cells or basal cells suggest a role of MUC2 in epithelial renewal in airways. Moreover, the expression pattern of MUC2, MUC5AC and MUC5B is in agreement with a previous report that investigated the mucociliary differentiation-dependent mucin gene expression in bronchial cells cultured in presence of retinoic acid (66). Following retinoic acid treatment of retinoid-deficient human tracheobronchial epithelial cell cultures, induction of mucin gene expression occurs sequentially : MUC2, MUC5AC, MUC5B were upregulated at 24, 48 and 72h, respectively. This study indicates that MUC2 mRNA expression is an early marker of mucous differentiation whereas MUC5AC and MUC5B mRNA are expressed later, during more advanced stages of mucous differentiation (66).

MUC5B and *MUC7* define mutually exclusive cellular compartments within submucosal glands, respectively mucous acini and a subpopulation of serous acini (52). This differential expression of mucin genes in submucosal glands might reflect differences in the differentiation state of these two cell types, serous cells being replaced by mucous cells in response to a variety of airway insults (4).

In contrast to *MUC5AC* and *MUC5B* which are expressed in specialized cells, *MUC1*, *MUC2* and *MUC4* are found in all epithelial cells of the surface epithelium, both in ciliated cells, goblet cells and Clara cells suggesting various functions of mucin gene besides mucus production (54,67). Moreover, *MUC4* is the first mucin gene to be expressed in the foregut (53). The primitive epithelial cells

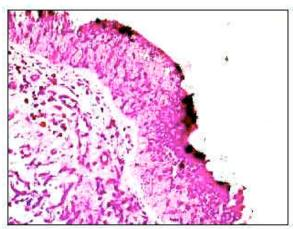

Figure 3. Dysplasia. Expression of *MUC5AC* gene mRNAs by *in situ* hybridization. The signal is strong in the upper part of the epithelium. Magnification, x400.

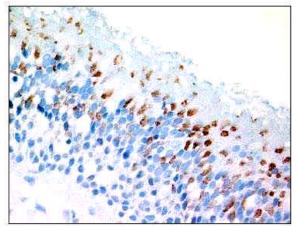

Figure 4. Normal bronchus adjacent to epidermoid carcinoma. Expression of MUC5AC protein by immunohistochemistry. The staining is strong in many suprabasal cells called small-mucous-granule cells. Magnification, x400.

have the potential to differentiate in all the epithelial cell types of the conducting airways and alveolar epithelium, suggesting that MUC4 has a great importance in lung development and cell differentiation.

MUC3 and *MUC6* have never been detected in normal adult and fetal respiratory tract by in situ hybridization and immunohistochemistry (50,51,53, 54,67-69). Only one study by northern blot has reported low levels of MUC3 mRNA in nonneoplastic tissue adjacent to carcinomas (70). MUC8 expression has been reported in normal bronchial epithelium by RT-PCR and immunohistochemistry in ciliated and mucus-secreting cells (67).

4. MUCIN GENE EXPRESSION IN LUNG CARCINOMAS AND PRECANCEROUS LESIONS

The alteration of the level and the expression pattern of mucin mRNA in lung adenocarcinoma or

carcinoma cell lines compared with normal tissue has been suggested using dot blot, northern blot or immunochemistry techniques but without distinction of histologic subtypes (70-72). Yu et al. (71) found overexpression of MUC5AC in thirteen carcinomas, eight adenocarcinomas and five squamous cell carcinomas (21,7 %) and overexpression of MUC5B in 10 carcinomas, six adenocarcinomas and four squamous cell carcinomas (16,7 %) by slot blot analysis. Seregni et al. (72) studying MUC1-MUC4 expression by northern blot analysis showed that the highest reactivity was observed for MUC2 and MUC4 mainly in the mucussecreting adenocarcinoma type. MUC3 and MUC5B were undetectable in the cancer specimens studied. Nguyen et al. (70) using the same technique found that squamous carcinoma overexpressed only MUC4 compared to nonneoplastic tissue adjacent to carcinomas. High levels of MUC3 and MUC4 expression could be detected in well differentiated adenocarcinomas.

In our laboratory, we have analyzed and compared the qualitative and semiquantitative pattern of expression of the different mucin genes (*MUC1-MUC7*) by *in situ* hybridization in normal mucosa, preneoplastic lesions of the bronchus, squamous cell carcinomas and adenocarcinomas of the lung. Additionally, the results were analyzed for a relationship between the expression of any particular mucin gene and the histologic subtype (54,73).

4.1 Precursor Lesions of Squamous Cell Carcinoma, Invasive Squamous Cell carcinoma

In hyperplasia (basal cell/goblet cell), metaplasia and dysplasia, the pattern of qualitative expression of mucin genes is similar to that determined for normal mucosae. Nevertheless quantitative variations of the MUC5AC and MUC4 expression levels are observed. In goblet cell hyperplasia, MUC5AC is overexpressed compared to normal mucosae, reflecting the increased number of goblet cells. MUC5AC is overexpressed in the upper part of the epithelium in basal cell hyperplasia, metaplasia and dysplasia (Figure 3) while in basal cells, *MUC5AC* is absent. Moreover, in our experience MUC5AC is overexpressed in normal bronchus epithelium adjacent to squamous cell carcinoma in comparison to the normal lobe (Figure 4) (54). The overexpression of this gene which is clearly related to mucous goblet cells in normal airways might be associated with mucous cell hyperplasia involving cell division and/or differentiation of small-granules mucous cells in precursor squamous lesions. These findings provide additionnal arguments in favor of a mucous cell origin of precursor lesions of squamous cell carcinoma, already suggested by experimental studies in hamsters (74). Proliferative changes were induced experimentally, by damaging the bronchial lining epithelium with a variety of physical or toxic agents. The earlier phase consisted of an increased number of small, basally located cells. These metaplastic cells in turn might be derived from proliferating mucous cells as suggested by the presence of many small mucous granules ultrastructurally in these metaplastic cells (2). It may also be true in humans because mucous cells can persist in preinvasive carcinoma and detection of traces of mucins is common in carcinomas of various types. Moreover, focal expression of cytokeratins that are usually

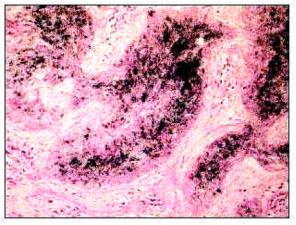

Figure 5. Well differentiated invasive squamous cell carcinoma. Expression of *MUC4* gene mRNAs by *in situ* hybridization. The signal is intense in the carcinomatous strands. Magnification, x200.

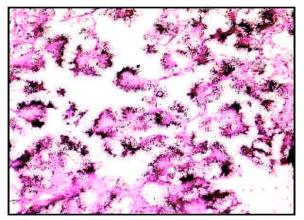

Figure 6. Mucinous type of bronchioloalveolar carcinoma. Expression of MUC5AC gene mRNAs by *in situ* hybridization. The signal is intense and diffuse in all carcinomatous cells. Magnification, x200.

associated with glandular phenotype as cytokeratin 7 can be found in squamous cell carcinoma (75). In in situ or invasive squamous cell carcinoma, when epidermoid differentiation processes are achieved, consisting of appearance of intracellular bridges and loss of ciliated and goblet cells, MUC5AC is downregulated and then labeling completely disappears, while MUC4 expression is maintained in all carcinomatous cells. MUC4 is expressed independently of mucus secretion both in normal airways or in various stages of epidermoid differentiation (54,67). In normal airways, it is expressed by basal cells and probably ciliated cells as well as collecting ducts and goblet cells. Its expression is associated with squamous metaplasia even with complete squamous cell differentiation, dysplasia and most of squamous cell carcinomas even well differentiated and keratinized (Figure 5). Moreover, we have shown (53) both that MUC4 is the earlier mucin gene expressed in the foregut, before epithelial differentiation into ciliated or secretory cells and that MUC5AC is acquired concomitantly to epithelial cell differentiation. These findings in adult squamous lesions and embryonic

respiratory tract might argue about the histogenetic theory of non-small-cell bronchogenic carcinoma originating from an immature precursor being perhaps a pluripotent mucous cell (2,76) and the distinctive role of MUC4 in lung carcinoma histogenesis. The mucin phenotype of this pluripotent mucous cell might be MUC5AC+, MUC4+.

MUC6 has been focally detected in one study by immunohistochemistry in normal peritumoral epithelium using a polyclonal antibody that recognize the TR sequences of this apomucin (67). No expression of *MUC3*, *MUC6* and *MUC7* is found in squamous lesions as in the normal respiratory surface epithelium (54). *MUC8* mRNA and protein have been detected in squamous cell carcinoma (67).

4.2. Adenocarcinoma

Lung adenocarcinomas express mucin mRNA which are expressed in normal respiratory mucosa (*MUC1*, *MUC2*, *MUC4*, *MUC5AC*, *MUC5B*, *MUC8*) and *MUC3* and/or *MUC6* mRNA which are not detected in normal lung by *in situ* hybridization (53,54,67,73). Interestingly, the expression pattern of mucin genes differs according to the histological subtypes of adenocarcinomas as defined by the WHO classification (16,73). Nonmucinous type of BACs and non BACs share the constant expression of *MUC1* and *MUC4*, the variable expression of *MUC2*, *MUC5AC* and *MUC5B* and the absence of *MUC6* expression (73).

Among adenocarcinomas, the mucinous type of BAC has a particular pattern of mucin gene expression since all mucin genes are expressed except MUC7. The expression of MUC5AC (Figure 6) and MUC5B is the most intense and diffuse among all subtypes. Coexpression of MUC1 and MUC3 is constant. Coexpression of MUC2, MUC4 and MUC6 is very frequent. This complex but homogeneous expression pattern in mucinous BAC is in agreement with the great cellular homogeneity of this type of adenocarcinoma (73). There is now limited but convincing evidence that BAC is distinct from typical adenocarcinoma of the lung. When restrictive criteria for diagnosis of bronchioloalveolar carcinoma are used, this tumour exhibits a better prognosis than the other types (77). Whether the histological subtype is a prognostic factor in BAC, remains debated (78). A characteristic feature of the biology of BAC is the development of multifocal lesions within the lung parenchyma, the high frequency of diffuse pulmonary involvement with limited regional lymph node involvement and rare brain metastases (77). The different morphological and clinical patterns of the subtypes of BAC suggest that their biological behavior may differ. Clinically, the mucinous subtype is more strongly associated with diffuse pulmonary involvement than the nonmucinous subtype (79). There are already some molecular data that support the biological difference of mucinous type of BAC. A significantly higher frequency of K-ras mutations in the mucinous form of BAC than in the other subtypes has been demonstrated (80).

In lung, mucin gene expression may serve as a marker of cytodifferentiation. We showed that *MUC5AC* is expressed in goblet cells in normal respiratory mucosa and disappears when complete epidermoid differentiation is

achieved in metaplasia and squamous cell carcinoma (54). The great amount and the constant expression of this mucin in mucinous type of BAC might indicate that this subtype of adenocarcinoma had sustained a well-differentiated phenotype similar to the goblet cell, correlated with a noninvasive pattern and a better prognosis than nonBACs (73).

The expression of secretory mucins MUC2, MUC5AC and MUC5B is associated both with the different histological subtypes of adenocarcinomas and mucous secretion (73). Mucous-secreting adenocarcinomas maintain focal MUC5AC and MUC5B expression. Non-secreting and poor differentiated adenocarcinomas lost both MUC5AC and MUC5B expression and maintain MUC2 mRNA expression. These results are in agreement with the previous report about MUC gene regulation in bronchial cells cultured in presence of retinoic acid already discussed about normal tissues (66). In this study, MUC2 expression is an early marker of mucous differentiation whereas MUC5AC and MUC5B mRNA are expressed later, during more advanced stages of mucous differentiation.

MUC3 and MUC6, which are not expressed in normal adult and fetal lung, are expressed in lung adenocarcinomas (73). The MUC6 gene is clustered with MUC2, MUC5AC, and MUC5B (in that order) at chromosomal location 11p15.5 (36). All four of the mucin genes show different expression patterns in vivo both in normal tissues and carcinomas suggesting that the regulation of this gene cluster is complex. However, the pattern of expression in mucinous type of BAC (i.e MUC2, MUC5AC, MUC5B and MUC6) might support some co-regulatory features for the 11p15.5 mucin gene cluster. MUC6 is with MUC5AC primarily expressed in the stomach where MUC5AC is associated with surface mucous epithelial cells and MUC6 with pyloric mucous gland cells (68). Honda et al. (81) previously described a subtype of mucinous bronchioloalveolar carcinoma expressing gastric mucins by histochemistry so called «gastric-type pulmonary carcinoma», morphologically indistinct from the other subtypes of mucinous BAC. Histochemically, this subtype is characterized by carcinoma cells (located in the protruding portions of the papillary structures) that differentiate as gastric-type surface mucous cells and carcinoma cells in the indented portions that differentiate as pyloric gland-type mucous cells. Heterotopic gastric mucosa was considered to be the origin of these tumours especially since respiratory and digestive tracts are foregut derivatives. The expression of «gastric» mucins has already been described in various sites including mucous metaplasia of the pancreatic duct and pancreatic ductal adenocarcinoma (82). This particular phenotype seems to be associated with malignant progression. We believe as others (67) that the expression pattern of mucin genes in lung carcinomas, particularly MUC3 and MUC6 genes in mucinous BAC, supports that lung carcinomas originate from a common endodermal precursor cell with the potential for multicellular differentiation (76) including expression of mucins of gastric type.

Whereas we did not detect MUC4 gene expression in normal type II pneumocytes (54) we found it in type II pneumocyte hyperplasia. The other mucin genes were not detectable in this cell type. Adenocarcinomas could be separated in two categories depending upon mucin gene expression (73). On one hand, mucinous type of BAC is a very differentiated adenocarcinoma with both constant expression of the 11p15 mucin genes and phenotypic characteristics of the goblet-cell type. On the other hand, nonmucinous type of BAC and nonBAC share constant expression of *MUC1* and *MUC4*, as type II pneumocyte hyperplasia and focal expression of MUC5AC and MUC5B only in mucous-secreting areas. Finally, histological subtyping of adenocarcinomas might be more related to the degree of glandular differentiation than to the cellular origin.

5. PERSPECTIVE

In contrast to northern or slot blot analysis, in situ hybridization and immunohistochemistry allow the cellular localization of the signal. These techniques showed both that many tumors contain numerous residual normal cells which could be readily identified by morphological examination and that mucin genes can be expressed strongly by these entrapped cells ; for example *MUC5B* in submucosal glands and MUC4 in bronchioles. Moreover, a signal confined to one cellular type such as MUC5AC in normal tissue or a weak and diffuse signal in carcinoma such as MUC2 message can be distinguished even if negative cells are the major component. These data explain probably some conflicting results about the pattern of expression in epidermoid carcinoma and adenocarcinoma using blot analysis and show that the labeling intensity obtained by these two techniques is difficult to compare.

For several years, studies that focus on changes in the expression of mucin genes have suggested that their role exceed mucus production. The altered expression of mucin genes in bronchogenic carcinoma especially in well differentiated and keratinized epidermoid carcinoma and preneoplastic lesions suggests a role for some of them in neoplastic transformation and tumour progression. Moreover, the distinct profile of mucinous type of BAC supports the biological difference of this type of lung adenocarcinoma and the involvement of mucin genes in the cellular pathway of mucinous differentiation. From a clinical point of view, mucin genes could serve as diagnostic and prognostic markers. For instance, in the management of patients with BAC, detection of tumour markers in sputum or bronchial lavage fluid and bronchoalveolar lavage by immunohistochemistry could be of great importance since this type of carcinoma does not invade the bronchi. Histological diagnosis of BAC is often made using surgical specimens or samples obtained by transbronchial or needle biopsies. Further investigations are necessary to evaluate the potential utility of the aberrant expression of MUC3 and MUC6 in bronchial lavage fluid as a diagnostic argument of BAC recurrence.

The expression of mucin genes reflect a precise state of differentiation more complex than morphologic

differentiation grade which indicates only the similarity to normal glands. The study of the expression of mucin genes contributes to the determination of molecular basis of histopathological classification of lung carcinomas and supports the concept of a common cell origin from an immature and pluripotent mucous cell.

In the future, both studies about the regulation of mucin genes and the functional approach with knock out mice will allow the understanding of all the data accumulated with expression studies in cancers.

6. ACKNOWLEDGMENTS

This work was supported by grants from the « Association pour la Recherche sur le Cancer » and the « CHU de Lille » (contrat n°96/09.29/95,95) and the « Ligue contre le Cancer du Pas de Calais ». The authors would like to acknowledge the members of EU consortium (contract n°CEE BMH4-CT98-3222), especially Ingemar Carlstedt and Leonor David for providing antibodies and M.C. Dieu, E. Deschodt, V. Vervaecke and V. Dumetz for excellent technical assistance. Contract grant sponsor: Association pour la Recherche sur le Cancer and CHU de Lille. Contract grant number: 96/09.29/95,95

7. REFERENCES

1. Jeffery P.K., D.Gaillard & S. Moret: Human airway secretory cells during development and in mature airway epithelium. *Eur Respir J* 5, 93-104 (1992)

2. Trump B.F., E.M. McDowell, F. Glavin, L.A. Barrett, P.J. Becci, W. Schurch, H.E. Kaiser & C.C. Harris: The respiratory epithelium. III. Histogenesis of epidermoid metaplasia and carcinoma in situ in the human. *J Natl Cancer Inst* 61, 563-575 (1978)

3. RogersA.V., A. Dewar, B. Corrin & P.K. Jeffery: Identification of serous-like cells in the surface epithelium of human bronchioles. *Eur Respir J* 6, 498-504 (1993)

4. D.F. Rogers: Airway goblet cells: responsive and adaptable front-line defenders. *Eur Respir J* 7, 1690-1706 (1994)

5. Gaillard D.A., A.V. Lallement, A.F. Petit & E.S. Puchelle: In vivo ciliogenesis in human fetal tracheal epithelium. *Am J Anat* 185, 415-428 (1989)

6. Ayers M.M. & P.K. Jeffery: Proliferation and differentiation in mammalian airway epithelium. *Eur Respir J* 1, 58-80 (1988)

7. McDowell E.M., T. Ben Newkirk, C. S. Chang & L.M. De Luca: Differentiation of tracheal mucociliary epithelium in primary cell culture recapitulates normal fetal development and regeneration following injury in hamsters. *Am J Pathol* 129, 511-522 (1987)

8. B.Corrin: Development of the lungs ; perinatal and development lung disease. In : Pathology of the lungs. Eds : Churchill Livingstone, London 35-78 (2000)

9. Evans M.J., L.J.Cabral & G. Freeman: Role of the Clara cell in renewal of the bronchiolar epithelium. *Lab Invest* 6, 648-655 (1978)

10. Evans M.J., S.G. Shami, L.J. Cabral-Anderson & N.P. Dekker: Role of nonciliated cells in renewal of the bronchial epithelium of rats exposed to NO2. *Am J Pathol* 123, 126-133 (1986)

11. Adamson I.Y. & D.H. Bowden: The type 2 cell as progenitor of alveolar epithelial regeneration. A cytodynamic study in mice after exposure to oxygen. *Lab Invest* 30, 35-42 (1974)

12. Evans M.J., L.J. Cabral, R.J.Stephens & G. Freeman: Transformation of alveolar type 2 cells to type 1 cells following exposure toNO2. *Exp Mol Pathol* 22, 142-150 (1975)

13. Mason R.J., M.C. Williams, H.L. Moses, S. Mohla & M.A. Berberich: Stem cells in lung development, disease, and therapy. *Am J Respir Cell Mol Biol* 16, 355-363 (1997)

14. Hoffman P.C., A.M. Mauer & E.E.Vokes: Lung cancer. *Lancet* 5, 479-85 (2000)

15. Travis W.D., L.B.Travis & S.S. Devesa: Lung Cancer. *Cancer* 75, 191-202 (1995)

16. WD Travis, TV Colby, B Corrin, Y Shimosato & E Brambilla. In: Histological typing of lung and pleural tumors. International Histological Classification of Tumours. Third Edition, Eds: WHO, Geneva. (1999)

17. Charloux A., M. Rossignol, A. Purohit, D. Small, N. Wolkove, G. Pauli, E. Quoix & H. Kreisman: International differences in epidemiology of lung adenocarcinoma. *Lung Cancer* 16, 133-143 (1997)

18. Valaitis J., S.Warren & D.Gamble: Increasing incidence of adenocarcinoma of the lung. *Cancer* 47, 1042-1046 (1981)

19. Hoffmann D., A. Rivenson & S.S. Hecht: The biological significance of tobacco-specific N-nitrosamines: smoking and adenocarcinoma of the lung. *Crit Rev Toxicol* 26, 199-211 (1996)

20. Sunday M.E., C.G. Willett, S.A. Graham, V.I. Oreffo, R.I. Linnoila & H. Witschi: Histochemical characterization of non-neuroendocrine tumors and neuroendocrine cell hyperplasia induced in hamster lung by 4-(methylnitrosamino)-1-(3-pyridyl)-1-butanone with or without hyperoxia. *Am J Pathol* 147, 740-752 (1995)

21. Auerbach O. & L.Garfinkel: The changing pattern of lung carcinoma. *Cancer* 68, 1973-1977 (1991)

22. Barsky, S. Cameron, R. Osann, K. Tomita D & E.C. Holmes: Rising incidence of bronchioloalveolar lung

carcinoma and its unique clinicopathologic features. *Cancer* 73, 1163-1170 (1994)

23. Thiberville L., P. Payne, J. Vielkinds, J. LeRiche, D. Horsman, G. Nouvet, B. Palcic & S. Lam: Evidence of cumulative gene losses with progression of premalignant epithelial lesions to carcinoma of the bronchus. *Cancer Res* 55, 5133-5139 (1995)

24. Saccomanno G., V.E. Archer, O. Auerbach, R.P. Saunders & L.M. Brennan: Development of carcinoma of the lung as reflected in exfoliated cells. *Cancer* 33, 256-270 (1974)

25. Auerbach O., G. Saccomanno, M. Kuschner, R.D. Brown & L. Garfinkel: Histologic findings in the tracheobronchial tree of uranium miners and non-miners with lung cancer. *Cancer* 42, 483-489 (1978)

26. Boers J.E., G.P. Ten Velde & F.B. Thunnissen: P53 in squamous metaplasia: a marker for risk of respiratory tract carcinoma. *Am J Respir Crit Care Med* 153, 411-416 (1996)

27. Brambilla E., S. Gazzeri, S. Lantuejoul, J.L. Coll, D. Moro, A. Negoescu & C. Brambilla: P53 mutant immunophenotype and deregulation of p53 transcription pathway (Bcl2, Bax, and Waf1) in precursor bronchial lesions of lung cancer. *Clin Cancer Res* 4, 1609-1618 (1998)

28. E Brambilla & S Gazzeri. P53 pathway and lung cancer. In: Lung tumors. Fundamental Biology and Clinical Management. Eds: Marcel Dekker, Inc. New York. (1999)

29. Belinsky S.A., K.J. Nikula, W.A. Palmisano, R. Michels, G. Saccomanno, E.Gabrielson, S.B.Baylin & J.G. Herman: Aberrant methylation of p16 INK4a is an early event in lung cancer and a potential biomarker for early diagnosis. *Proc Natl Acad Sci* 95, 11891-11896 (1998)

30. Gendler S.J.& A.P. Spicer: Epithelial mucin genes. *Annu Rev Physiol* 57, 607-634 (1995)

31. Van Klinken B.J., J.H.Dekker, A. Buller & A.W. Einerhand: Mucin gene structure and expression: protection vs. adhesion. *Am J Physiol* 269, G613-G627 (1995)

32. Biesbrock A.R., L.A. Bobek & M.J. Levine: MUC7 gene expression and genetic polymorphism. *Glycoconj J* 14, 415-422 (1997)

33. Shankar V., M.S. Gilmore, R.C. Elkins & G.P. Sachdev: A novel human airway mucin cDNA encodes a protein with unique tandem-repeat organization. *Biochem J* 300, 295-298 (1994)

34. Lapensée L., Y. Paquette & G. Bleau: Allelic polymorphism and chromosomal localization of the human oviductin gene (MUC9). *Fertil Steril* 68, 702-708 (1997) 35. Williams S., M. McGuckin, D. Gotley, H. Eyre, G. Sutherland & T. Antalis: Two novel mucin genes down-

regulated in colorectal cancer identified by differential display. *Cancer Res* 59, 4083-4089 (1999)

36. Pigny P., V.Guyonnet-Dupérat, A.S. Hill, W.S. Pratt, S. Galiègue-Zouitina, M.C. D'hooge, A. Laine, I. Van-Seuningen, P. Degand, J.R. Gum, Y.S. Kim, D.M. Swallow, J.P. Aubert & N. Porchet: Human mucin genes assigned to 11p15.5: identification and organization of a cluster of genes. *Genomics* 38, 340-352 (1996)

37. Porchet N., P. Pigny, M.P. Buisine, V. Debailleul, P. Degand, A. Laine & J.P. Aubert: Human mucin genes: genomic organization and expression of MUC4, MUC5AC and MUC5B. *Biochem Soc Trans* 23, 800-805 (1995)

38. N. Jentoft: Why are proteins O-glycosylated? *Trends Biochem Sci* 15, 291-294 (1990)

39. Hudson M.J.H., G.W.H. Stamp, M.A. Hollingworth, M. Pignatelli & E.N. Lalani: MUC1 expressed in PanC1 cells decreases adhesion to type1 collagen but increases contraction in collagen lattices. *Am J Pathol* 148, 951-960 (1996)

40. Sternberg L.R., J.C. Byrd, C.K. Yunker, S. Dudas, V.K. Hoon & R.S. Bresalier: Liver colonization by human colon cancer cells is reduced by antisense inhibition of MUC2 mucin synthesis. *Gastroenterology* 116, 363-371 (1999)

41. Carraway K.L., S.A. Price-Schiavi, M. Komatsu, N. Idris, A. Perez, P. Li, S. Jepson, X. Zhu, M.E. Carvajal & C.A. Carraway: Multiple facets of sialomucin complex/MUC4, a membrane mucin and erbb2 ligand, in tumors and tissues (Y2K update). *Front Biosci* 5, D95-D107 (2000)

42. Komatsu M., L. Tatum, N.H. Altman, C.A. Carothers, K.Carraway & L. Carraway: Potentiation of metastasis by cell surface sialomucin complex (rat MUC4), a multifunctional anti-adhesive glycoprotein. *Int J Cancer* 87, 480-486 (2000)

43. Buisine M.P., A. Janin, V. Maunoury, J.P. Audie, M.P. Delescaut, M.C. Copin, J.F. Colombel, P. Degand, J.P. Aubert, & N. Porchet : Aberrant expression of a human mucin gene (MUC5AC) in rectosigmoid villous adenoma. *Gastroenterology* 110, 84-91 (1996)

44. Yonezawa S., S. Kazunobu, M. Nomoto, H. Kitamura, K. Nagata, Y. Arimura, S.Tanaka, M.A. Hollingsworth, B. Siddiki, Y. S. Kim & E. Sato: MUC2 gene expression is found in non invasive tumors but not in invasive tumors of pancreas and liver. *Hum Pathol* 28, 344-352 (1997)

45. Kim S.Y., J.R. Jr Gum & I. Brockhausen: Mucin glycoproteins in neoplasia. *Glycoconj* 13, 693-707 (1996)

46. Porchet N., V.C. Nguyen, J. Dufossé, J.P. Audié, V. Guyonnet-Dupérat, M.S. Gross, C. Denis, P. Degand, A. Bernheim & J.P. Aubert: Molecular cloning and chromosomal localization of a novel human tracheobronchial mucin cDNA containing tandemly repeated

sequences of 48 base pairs. *Biochem Biophys Res Commun* 175, 414-422 (1991)

47. Aubert J.P., N. Porchet, M. Crepin, M. Duterque-Coquillaud, G. Vergnes, M. Mazzuca, B. Debuire, D. Petitprez & P. Degand: Evidence for different human tracheobronchial mucin peptides deduced from nucleotide cDNA sequences. *Am J Respir Cell Mol Biol* 5, 178-185 (1991)

48. Bobek L.A., H. Tsai, A.R. Biesbrock & M.J. Levine: Molecular cloning, sequence, and specificity of expression of the gene encoding the low molecular weight human salivary mucin (MUC7). *J Biol Chem* 268, 20563-20569 (1993)

49. Dohrman A., T. Tsuda, E. Escudier, M. Cardone, B. Jany, J. Gum, Y. Kim & C. Basbaum: Distribution of lysozyme and mucin (MUC2 and MUC3) mRNA in human bronchus. *Exp Lung Res* 20, 367-380 (1994)

50. Audié J.P., A. Janin, N. Porchet, M.C. Copin, B. Gosselin & J.P. Aubert: Expression of human mucin genes in respiratory, digestive, and reproductive tracts ascertained by in situ hybridization. *J Histochem Cytochem* 41, 1479-1485 (1993)

51. Reid C.J., S.Gould & A. Harris: Developmental expression of mucin genes in the human respiratory tract. *Am J Respir Cell Mol Biol* 17, 592-598 (1997)

52. Sharma P., L. Dudus, P.A. Nielsen, H. Clausen, J.R. Yankaskas, M.A. Hollingworth & J.F. Engelhardt: MUC5B and MUC7 are differentially expressed in mucous and serous cells of submucosal glands in human bronchial airways. *Am J Resp Cell Mol Biol* 19, 30-37 (1998)

53. Buisine M.P., L. Devisme, M.C. Copin, M. Durand-Reville, B. Gosselin, J.P. Aubert & N. Porchet: Developmental mucin gene expression in the human respiratory tract. *Am J Respir Cell Mol Biol* 20, 209-218 (1999)

54. Copin M.C., L. Devisme, M.P. Buisine, C.H. Marquette, A. Wurtz, J.P. Aubert, B.Gosselin & N. Porchet: From normal respiratory mucosa to epidermoid carcinoma: expression of human mucin genes. *Int J Cancer* 86, 162-168 (2000)

55. Herrmann A., J.R. Davies, G. Lindell, S.Martensson, N.H. Packer, D.M. Swallow & I. Carlstedt: Studies on the « insoluble » glycoprotein complex from human colon. Identification of reduction-insensitive MUC2 oligomers and C-terminal cleavage. *J Biol Chem* 274, 15828-15836 (1999)

56. Reis C.A., L. David, P.A. Nielsen, H. Clausen, K. Mirgorodskaya, P. Roepstorff & M. Sobrinho-Simöes: Immunohistochemical study of MUC5AC expression in human gastric carcinomas using a novel monoclonal antibody. *Int J Cancer* 74, 112-121 (1997)

57. Wickström C., J. Davies, G. Eriksen, E. Veerman & I. Carlstedt: MUC5B is a major gel-forming, oligomeric

mucin from human salivary gland, respiratory tract and endocervix: identification of glycoforms and C-terminal cleavage. *Biochem J* 334, 685-693 (1998)

58. Reis C.A., L.David, F. Carvalho, U. Mandel, C. de Bolos, E. Mirgorodskaya, H. Clausen & M. Sobrinho-Simoes: Immunohistochemical study of the expression of MUC6 mucin and co-expression of other secreted mucins (MUC5AC and MUC2) in human gastric carcinomas. *J Histochem Cytochem* 48, 377-388 (2000)

59. Jarrard J.A., R.I. Linnoila, H.Lee, S.M. Steinberg, H. Witschi & E. Szabo: MUC1 is a novel marker for the type II pneumocyte lineage during lung carcinogenesis. Cancer Res 58, 5582-5589 (1998)

60. McIlhinney R.A.J., S. Patel & M.E. Gore: Monoclonal antibodies recognizing epitopes carried on both glycolipids and glycoproteins of the human fat globule membrane. *Biochem J* 227, 155-162 (1985)

61. Lesuffleur T., N. Porchet, J.P. Aubert, D. Swallow, J.R. Gum, Y.S. Kim, F.X. Real & A. Zweibaum: Differential expression of the human mucin genes MUC1 to MUC5 in relation to growth and differentiation of different mucus-secreting HT-29 cell subpopulations. *J Cell Sci* 106, 771-783 (1993)

62. Thornton D.J., I. Carlstedt, M. Howard, P.L. Devine, M.R. Price & J.K. Sheehan: Respiratory mucins: identification of core proteins and glycoforms. *Biochem J* 316, 967-975 (1996)

63. Hovenberg H., J. Davies & I. Carlstedt: Different mucins are produced by the surface epithelium and the submucosa in human trachea: identification of MUC5AC as a major mucin from the goblet cells. *Biochem J* 318, 319-324 (1996)

64. Levine S.J., P. Larivee, C. Logun, C.W. Angus, F.P. Ognibene & J.H. Shelhamer: Tumor necrosis factor-alpha induces mucin hypersecretion and MUC-2 gene expression by human airway epithelial cells. *Am J Respir Cell Mol Biol* 12, 196-204 (1995)

65. Li J.D., A.F. Dohrman, M. Gallup, S. Miyata, J.R. Gum, Y.S. Kim, J.A. Nadel, A. Prince & C.B. Basbaum: Transcriptional activation of mucin by Pseudomonas aeruginosa lipopolysaccharide in the pathogenesis of cystic fibrosis lung disease. *Proc Natl Acad Sci USA* 94, 967-972 (1997)

66. Koo J.S., J.H. Yoon, T. Gray, D. Norford, A.M. Jetten & P. Nettesheim: Restoration of the mucous phenotype by retinoic acid in retinoid-deficient human bronchial cell cultures: changes in mucin gene expression. *Am J Respir Cell Mol Biol* 20, 43-52 (1999)

67. Lopez-Ferrer A., V. Curull, C. Barranco, M.Garrido, J. Lloreta, F.X. Real & C. de Bolos: Mucins as Differentiation Markers in Bronchial Epithelium. Squamous cell carcinoma and adenocarcinoma display

similar expression patterns. Am J Respir Cell Mol Biol 24, 22-29 (2001)

68. De Bolos C., M.Garrido & F.X. Real: MUC6 apomucin shows a distinct normal tissue distribution that correlates with Lewis antigen expression in the human stomach. *Gastroenterology* 109, 723-734 (1995)

69. Bartman A.E., M.P. Buisine, J.P. Aubert, G.A. Niehans, N.W. Toribara, Y.S. Kim, E.J. Kelly, J.E. Crabtree & S.B.Ho: The MUC6 secretory mucin gene is expressed in a wide variety of epithelial tissues. *J Pathol* 186, 398-405 (1998)

70. Nguyen P.L., G.A. Niehans, D.L. Cherwitz, Y.S. Kim & S.B. Ho: Membrane-bound (MUC1) and secretory (MUC2, MUC3, and MUC4) mucin gene expression in human lung cancer. *Tumour Biol.* 17 : 176-192 (1996)

71. Yu C.J., P.C. Yang, J.Y. Shew, T.M. Hong, S.C. Yang, Y.C. Lee, L.N. Lee, K.T. Luh & C.W. Wu: Mucin mRNA expression in lung adenocarcinoma cell lines and tissues. *Oncology* 53, 118-126 (1996)

72. Seregni E., C. Botti, C. Lombardo, A. Cantoni, A. Bogni, I. Cataldo & E. Bombardieri: Pattern of mucin gene expression in normal and neoplastic lung tissues. *Anticancer Res* 16, 2209-2213 (1996)

73. Copin M.C., M.P. Buisine, E. Leteurtre, C.H. Marquette, H. Porte, J.P. Aubert, B. Gosselin, & N. Porchet: Mucinous bronchioloalveolar carcinomas dysplay a specific pattern of mucin gene expression among primary lung adenocarcinomas. *Human Pathol* 32, 274-281 (2001)

74. Becci P.J., E.M. Mc Dowell & B.F. Trump. The respiratory epithelium: IV. Histogenesis of epidermoid metaplasia and carcinoma in situ in the hamster. *J Natl Cancer Inst* 61, 577-586 (1978)

75. Ramaekers F., C. Van Nierkerk, L. Poels, E. Schaafsma, A. Huysmans, H. Robben, G. Schaart & P. Vooijs: Use of monoclonal antibodies to keratin 7 in the differential diagnosis of adenocarcinomas. *Am J Pathol* 136, 641-655 (1990)

76. R. Yesner: Spectrum of lung cancer and ectopic hormones. *Pathol Annu* 13, 217-240 (1978)

77. Breathnach O.S., N. Ishibe, J. Williams, R.I. Linnoila, N. Caporaso & B.E. Johnson: Clinical features of patients with stages IIIB and IV bronchioloalveolar carcinoma of the lung. *Cancer* 86, 1165-1173 (1999)

78. F. Clayton: Bronchioloalveolar carcinomas. Cell types, patterns of growth and prognostic correlates. *Cancer* 57, 1555-1564 (1986)

79. Barsky S., R.Cameron, K.Osann, D. Tomita & E. Carmack Holmes: Rising incidence of bronchioloalveolar lung carcinoma and its unique clinicopathologic features. *Cancer* 73, 1163-1170 (1994)

80. Marchetti A., F. Buttitta, S. Pellegrini, A. Chella, G. Bertacca, A. Filardo, V. Tognoni, F. Ferreli, E. Signorini, C.A. Angeletti & G. Bevilacqua: Bronchioloalveolar lung carcinomas: K-ras mutations are constant events in the mucinous subtype. *J Pathol* 179, 254-259 (1996)

81. Honda T., H. Ota, K. Ishii, N. Nakamura, K. Kubo & T. Katsuyama: Mucinous bronchioloalveolar carcinoma with organoid differentiation simulating the pyloric mucosa of the stomach: clinicopathologic, histochemical, and immunohistochemical analysis. *Am J Clin Pathol* 109, 423-430 (1998)

82. Matsuzawa K., T. Akamatsu & T. Katsuyama: Mucin histochemistry of pancreatic duct cell carcinoma, with special reference to organoid differentiation simulating gastric pyloric mucosa. *Hum Pathol* 23, 925-933 (1992)

Key Words : Lung, Bronchus, Carcinoma, Mucin Gene, Expression, *In situ* Hybridization, Review

Send correspondence to: Dr Marie-Christine Copin, Service d'Anatomie et Cytologie Pathologiques, Hôpital Calmette, CHRU, Bd J. Leclercq, 59037 Lille Cedex, France, Tel: 33.3.20.44.49.85, Fax: 33.3.20.44.47.27 Email: mc-copin@chru-lille.fr